CASI di COLPOSCOPIA

per

ESERCITAZIONE

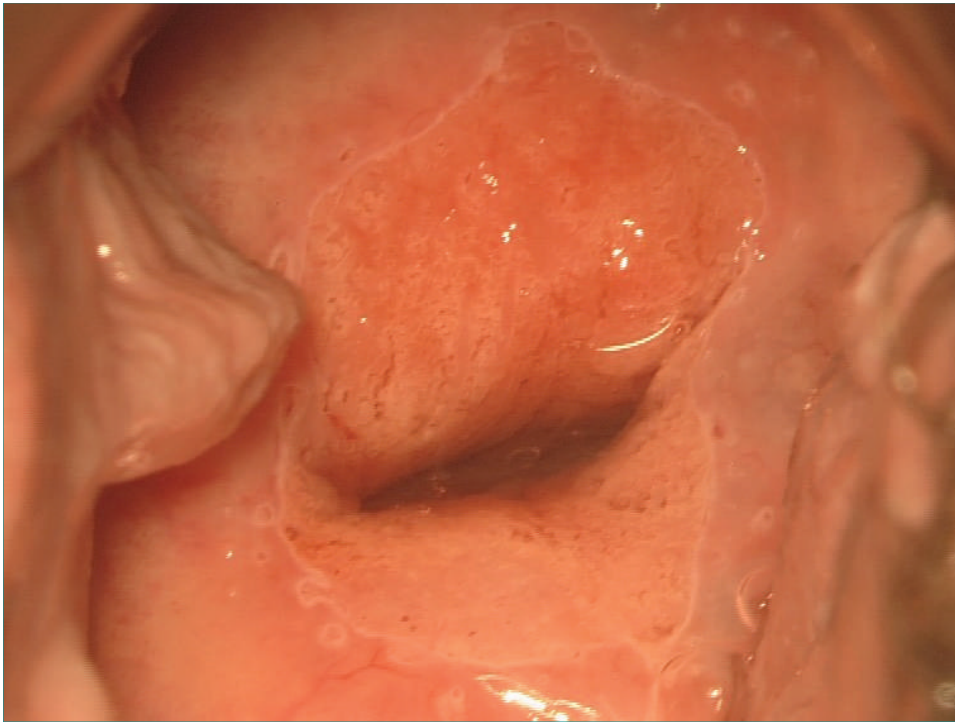

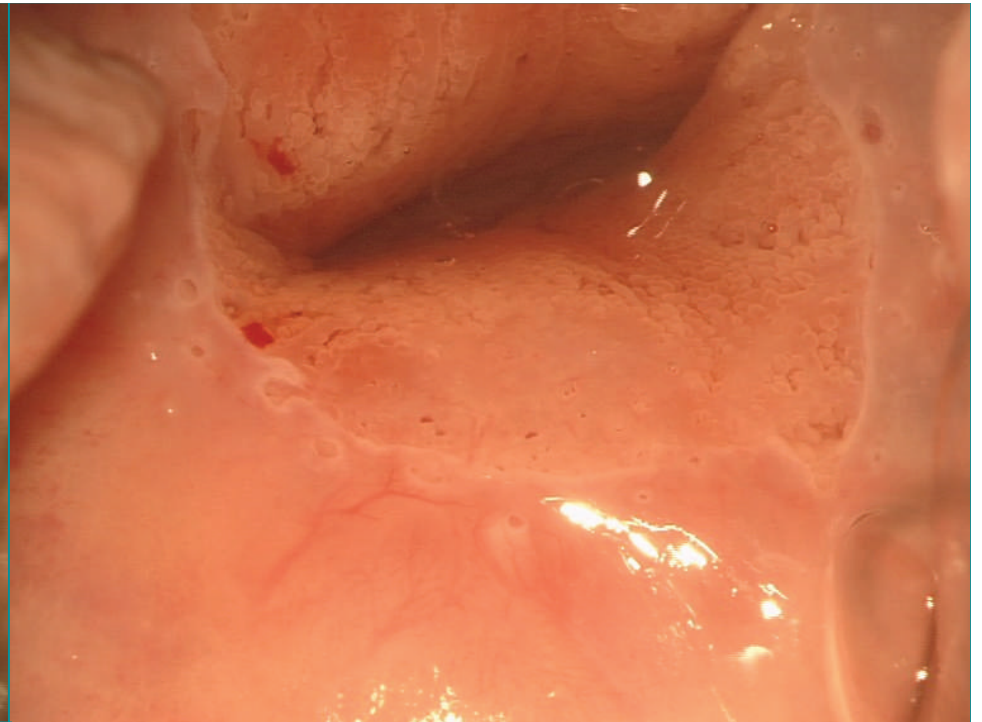

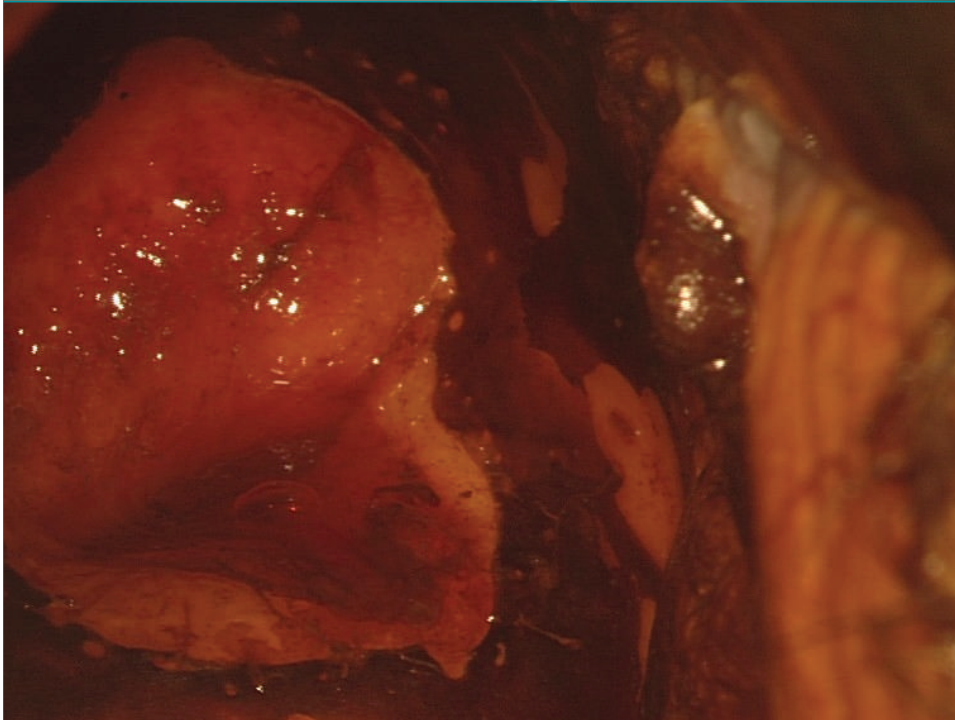

GSC visualizzata esocervicale
NTZ
Infezione da HPV



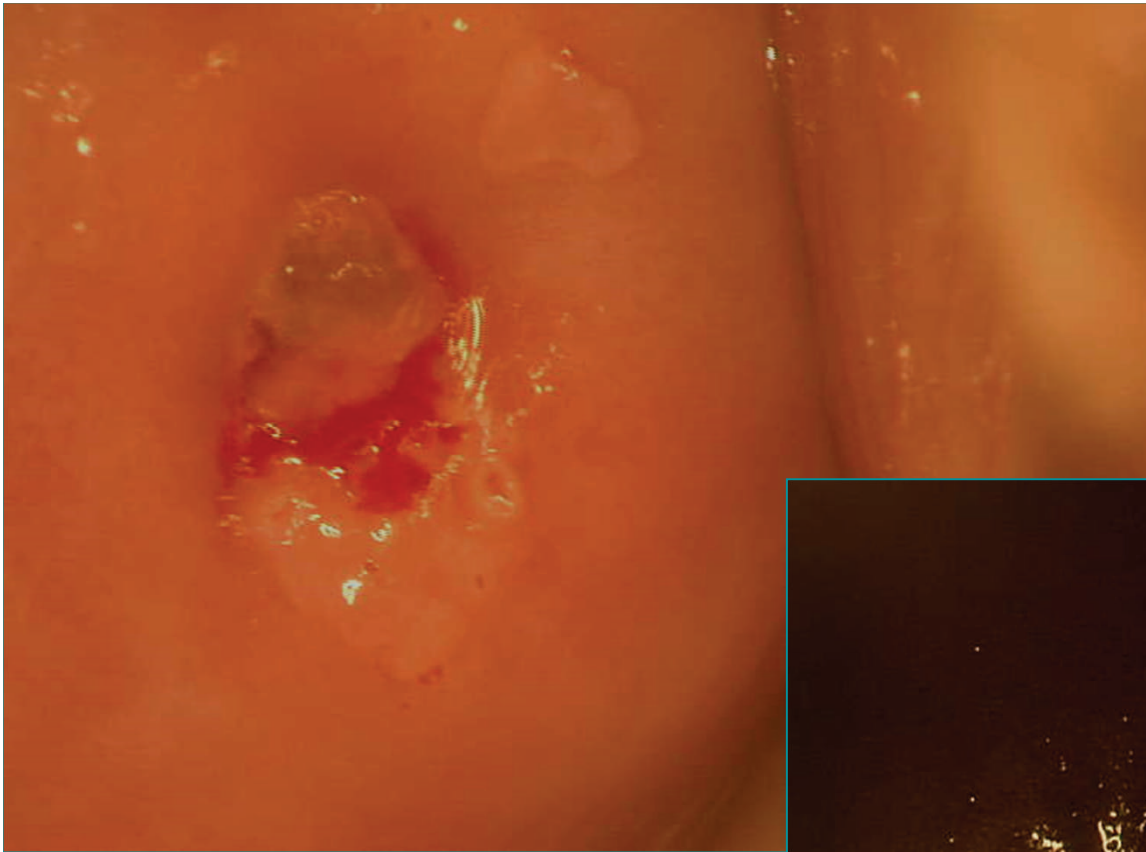

Muco denso all' OUE
GSC non vis.completamente
NTZ
EBS/condilomatosi





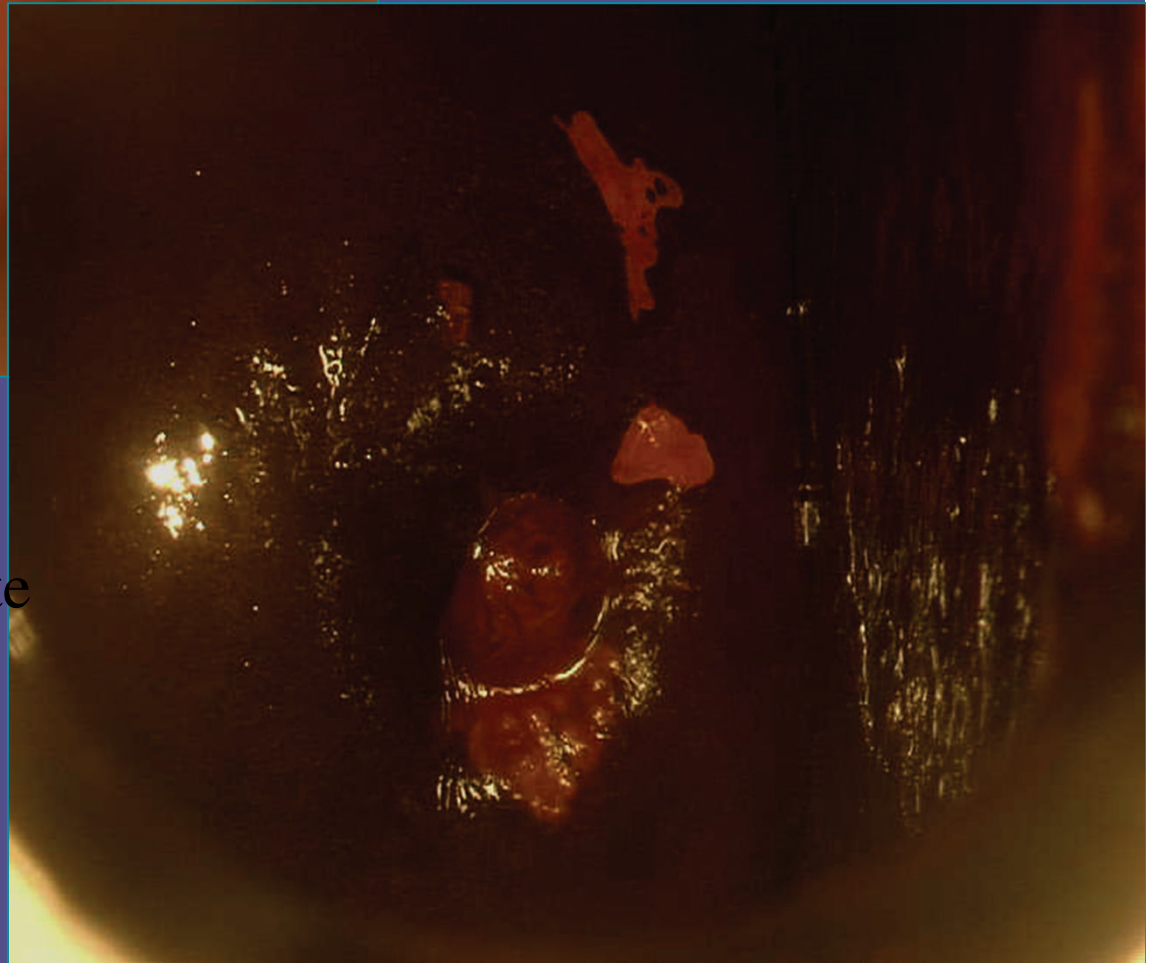

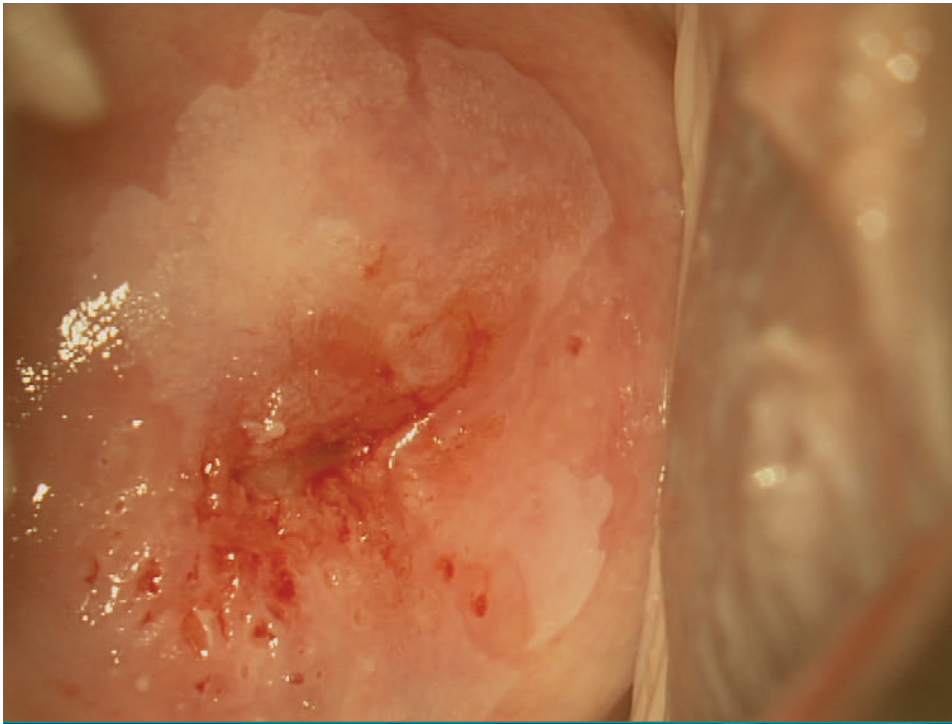

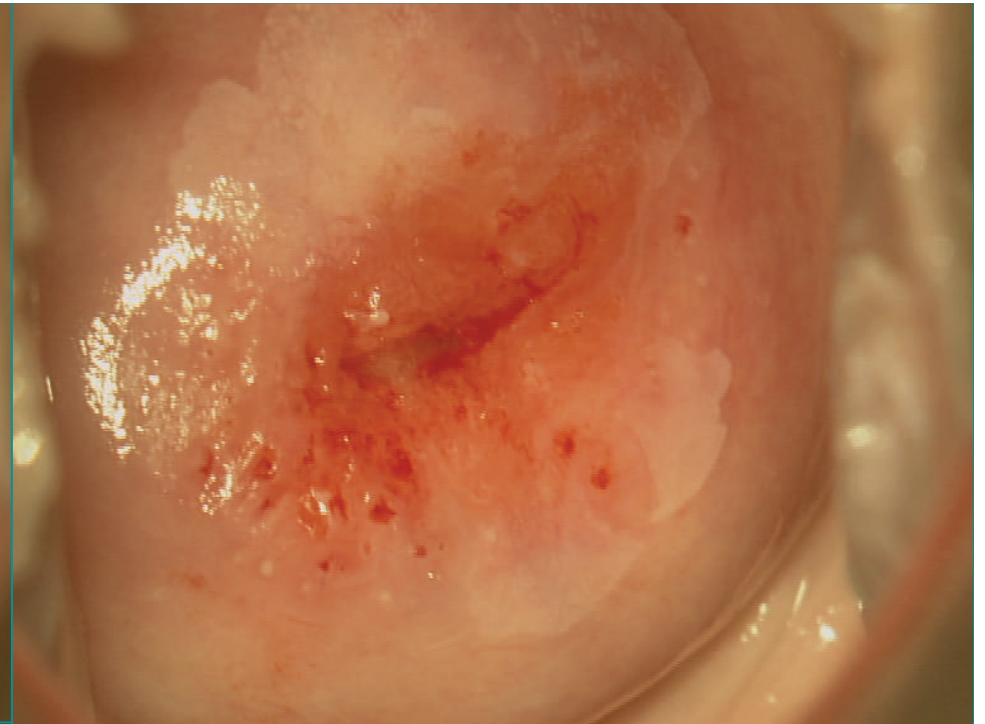

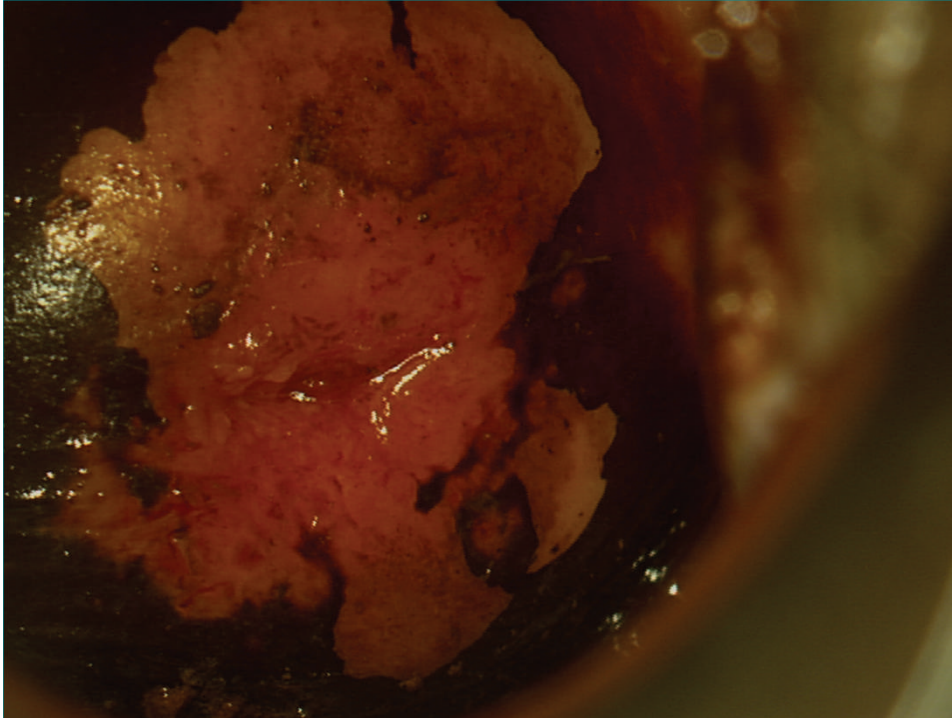

GSC periOUE

NTZ

Estesa ANTZ1(EBS,MR,PR)

Condilomatosi

ANTZ 1,CIN 1 + HPV1

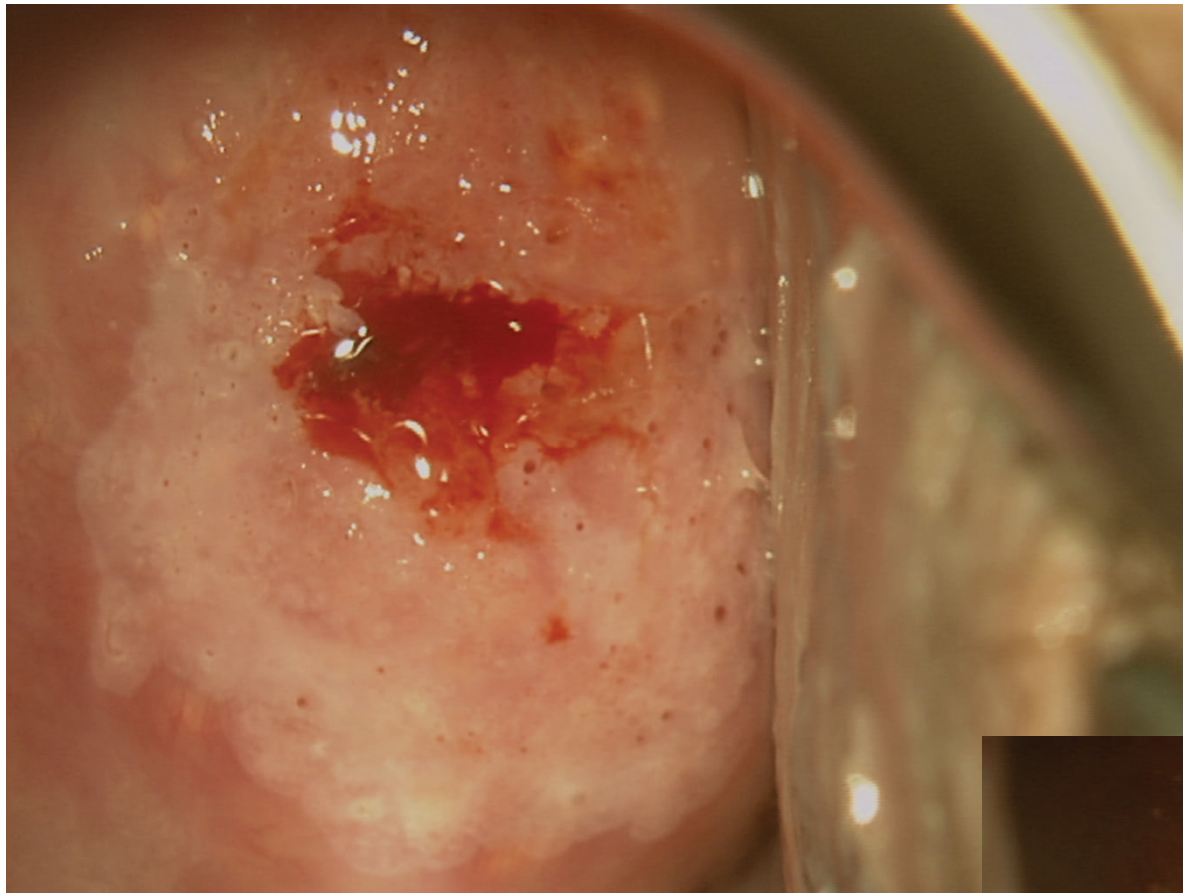

GSC visualizzata
 NTZ ore 2
 Estesa
 ANTZ1EBS), 2
 ANTZ 1-2,condiloma
 (EBI)
 CIN III + HPV



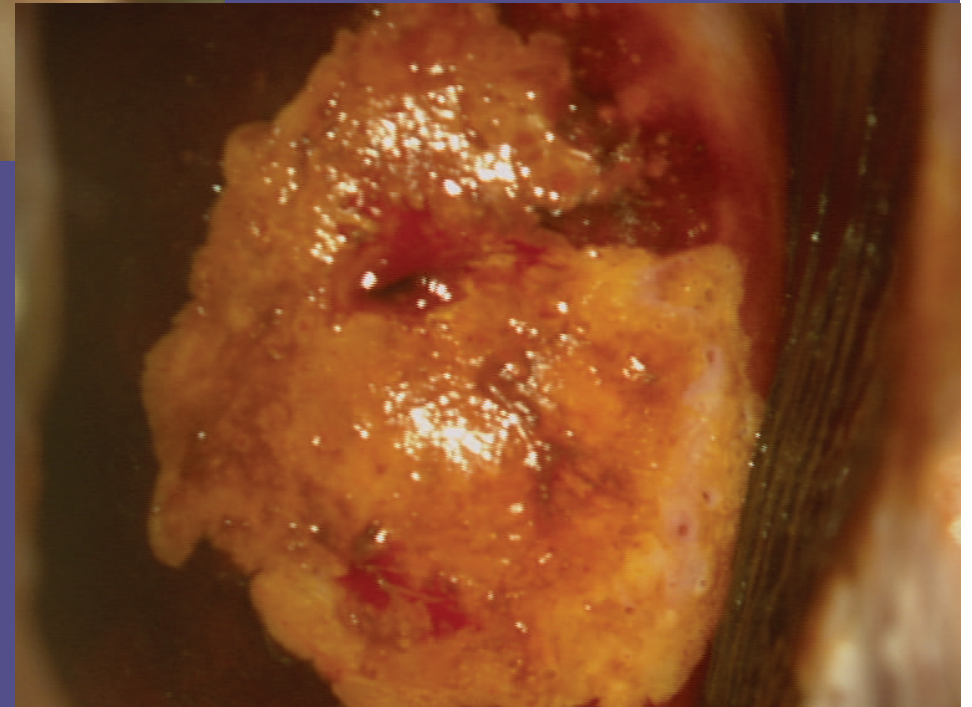

Vasi atipici ,microinvasivo

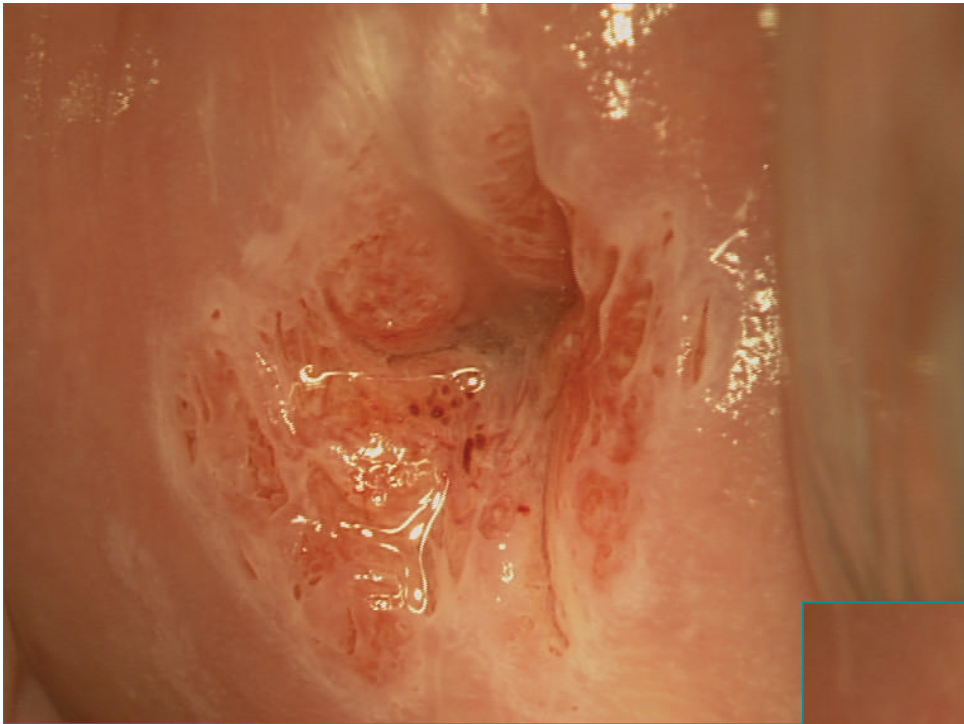

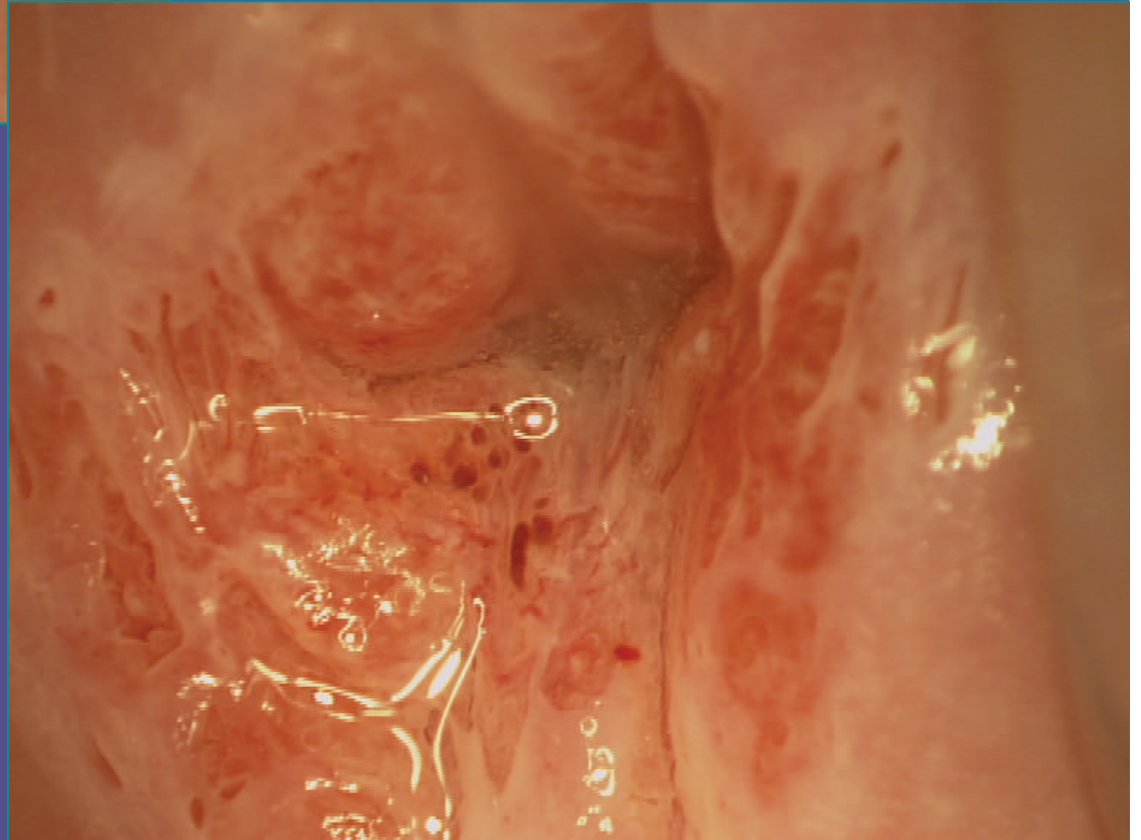

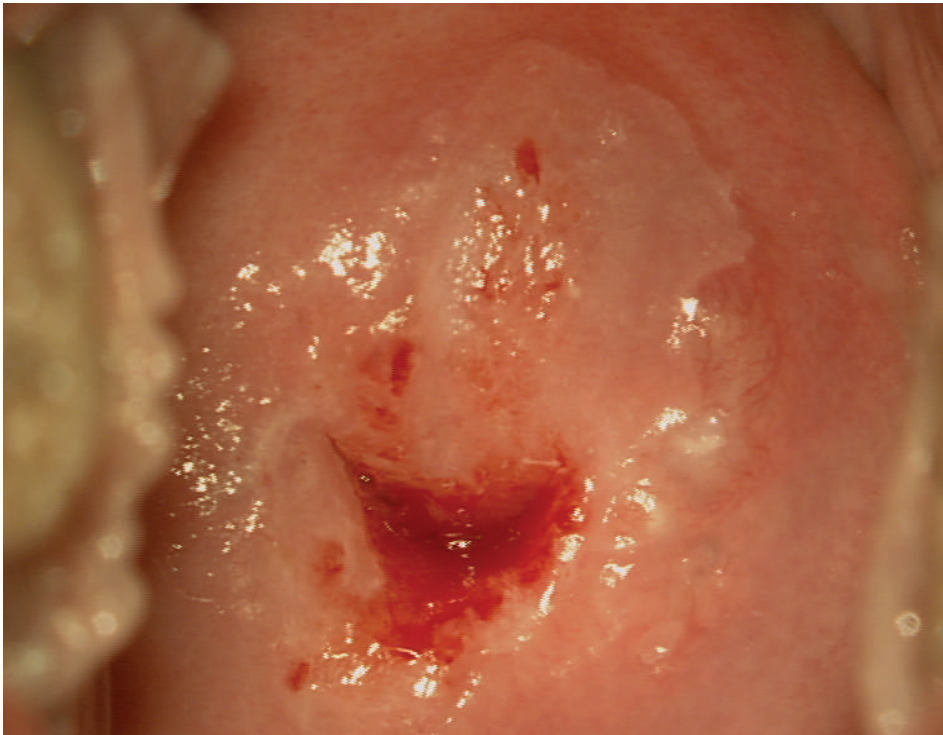

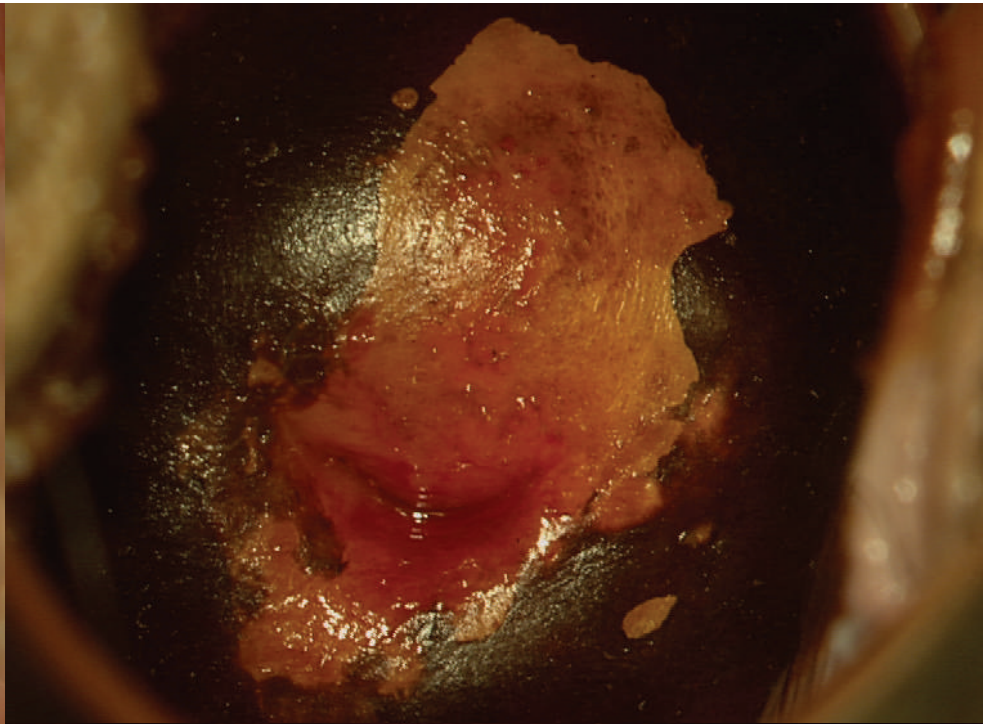

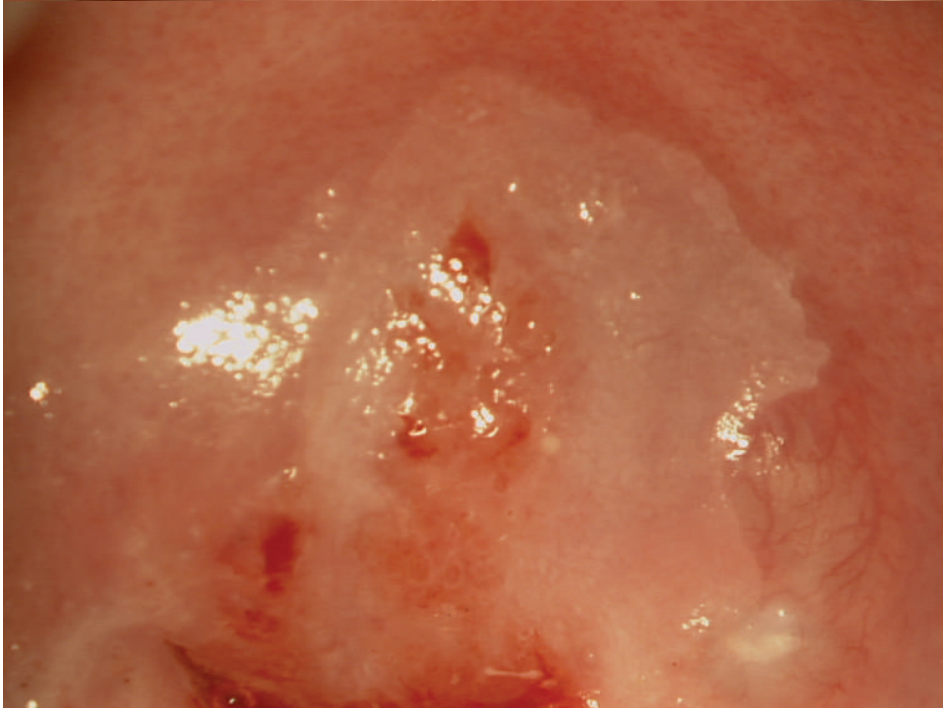

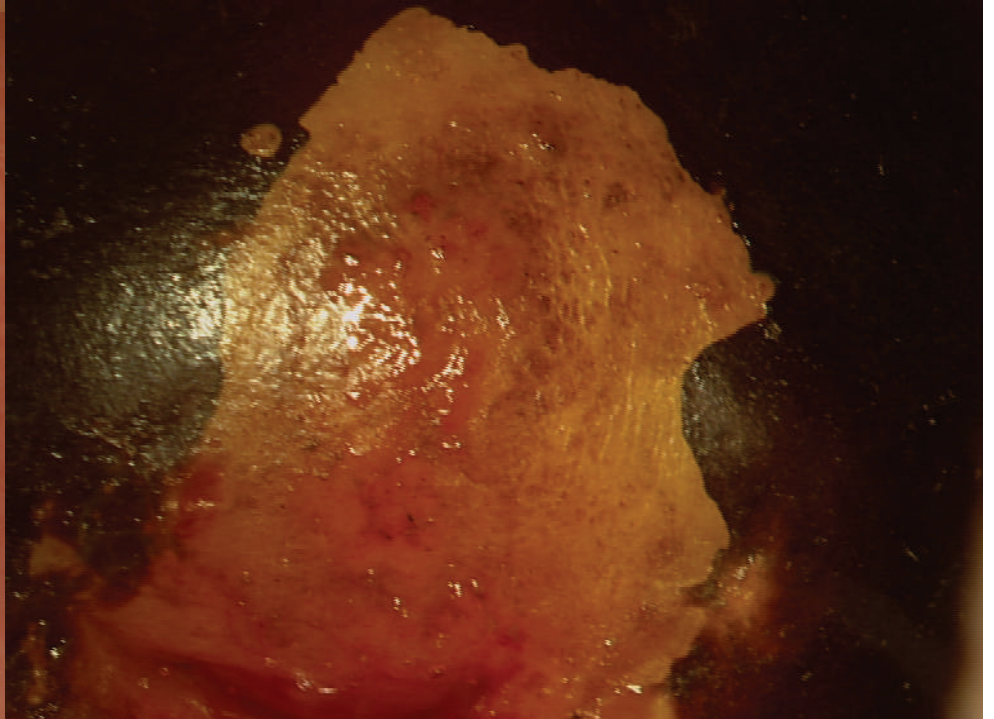

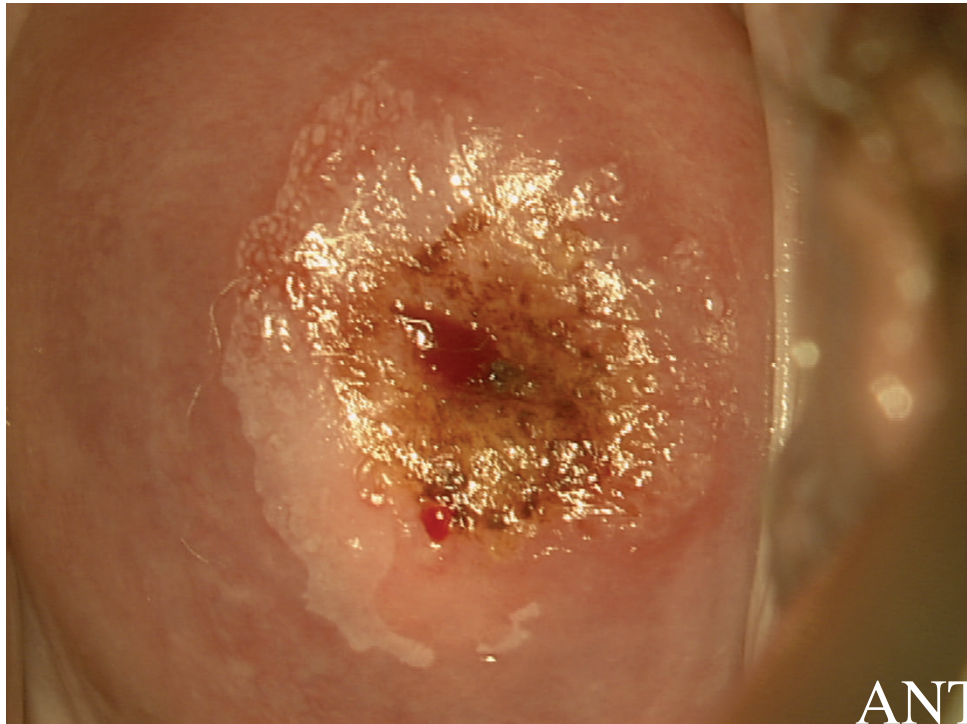

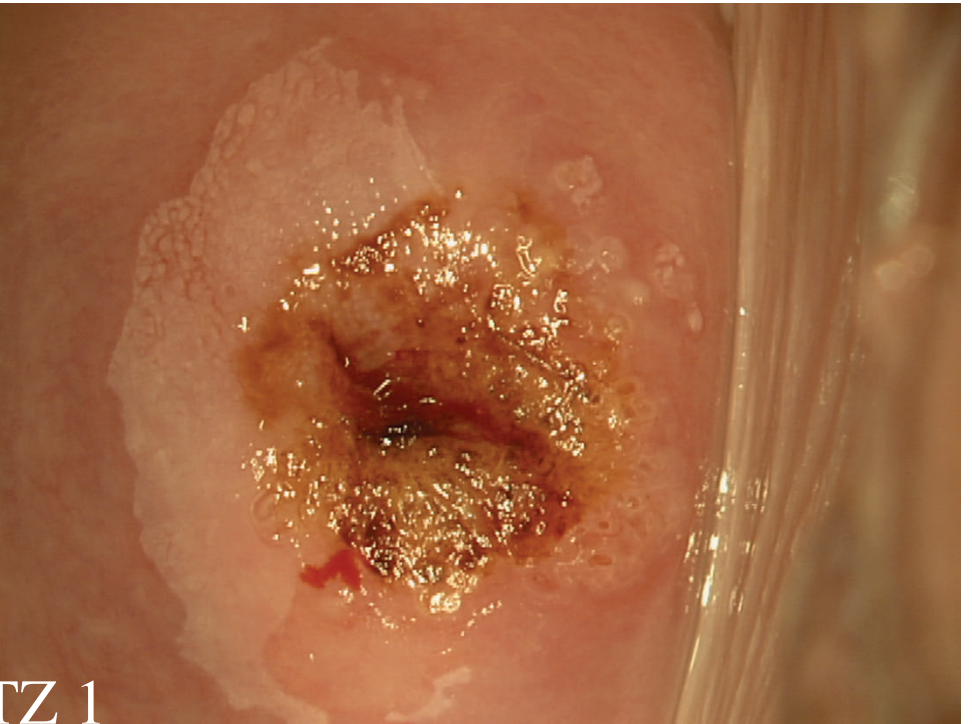

ANTZ 1



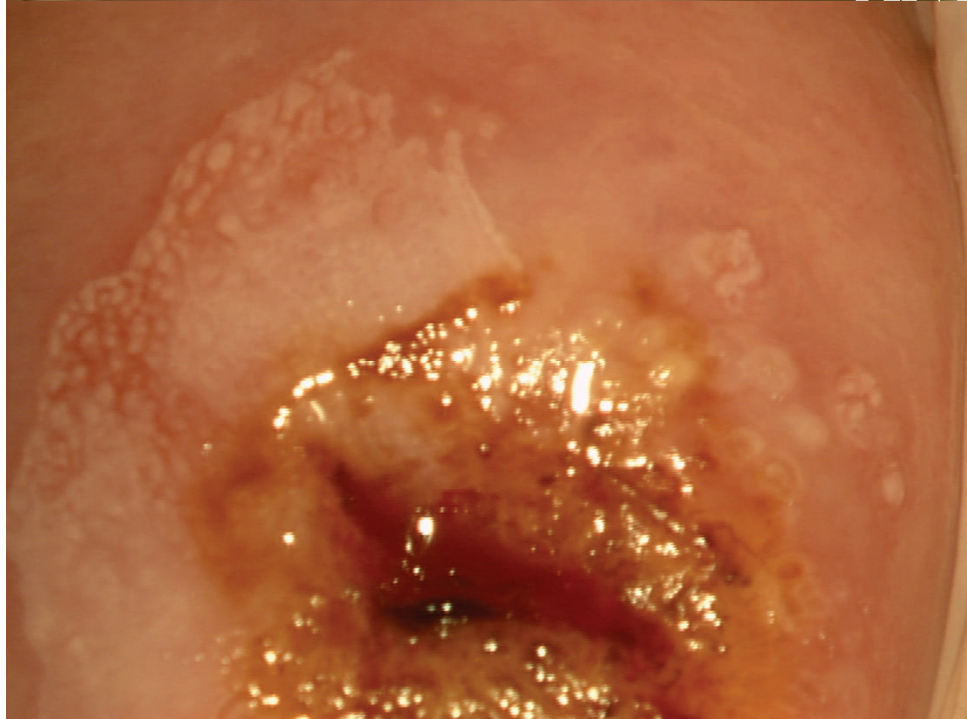

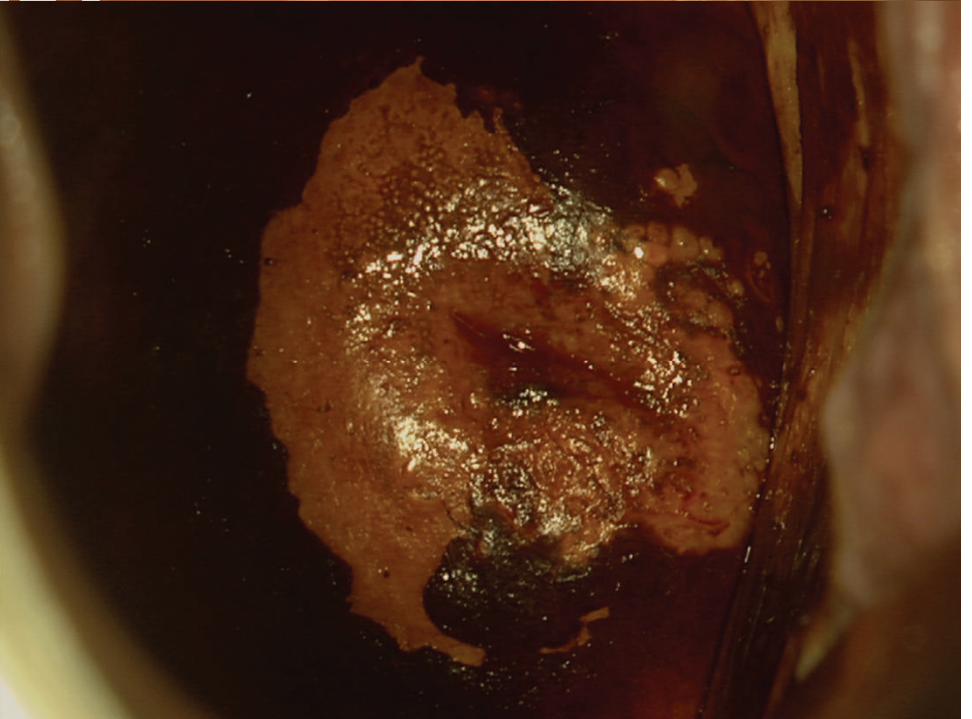

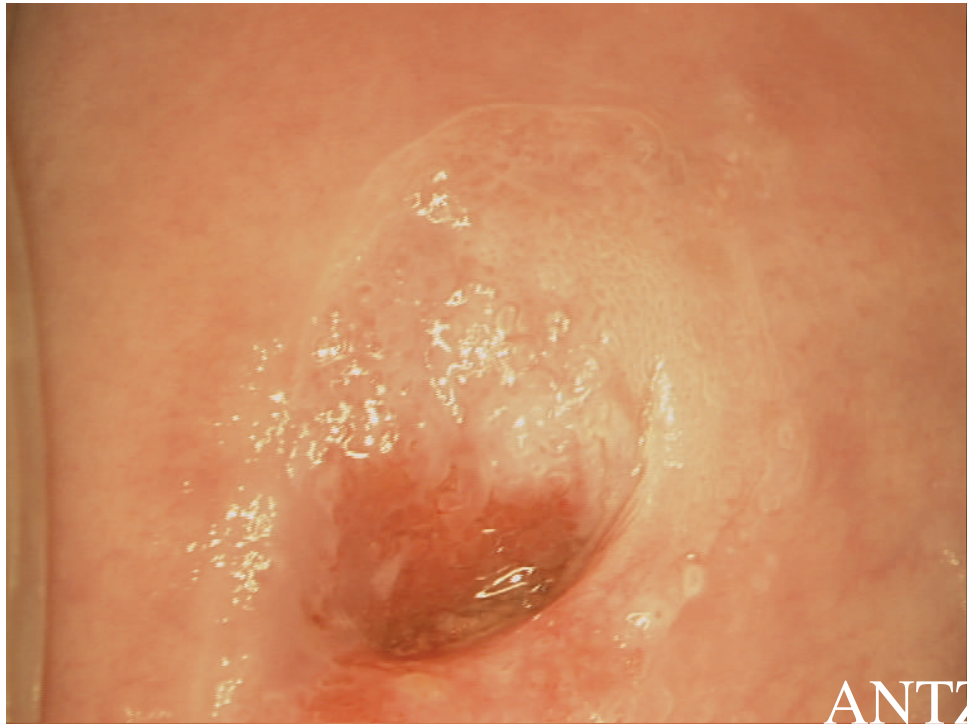

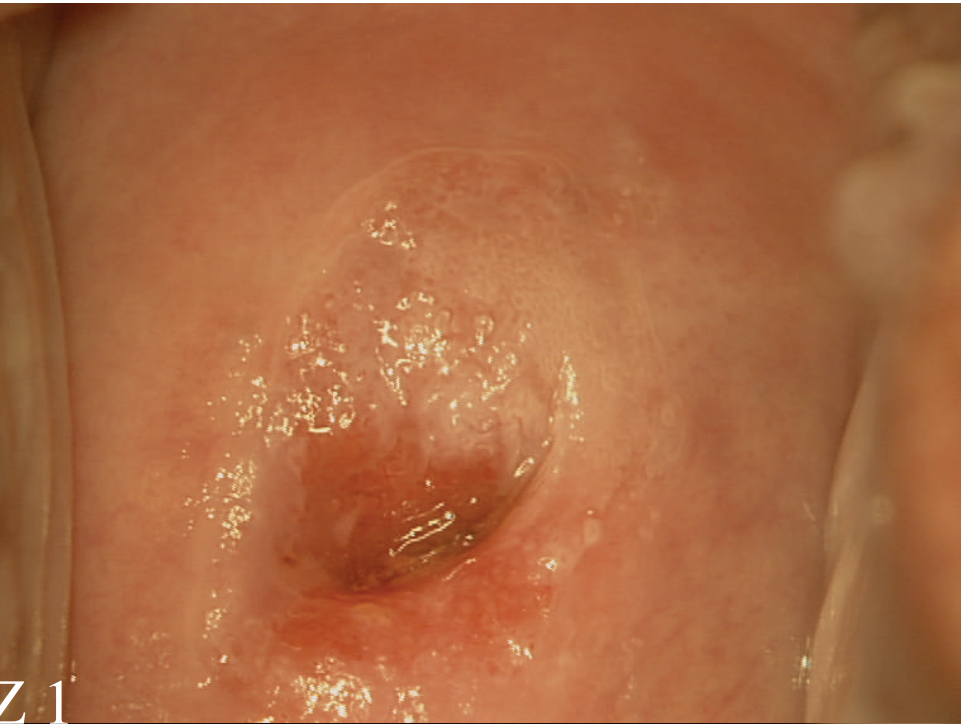

ANTZ 1



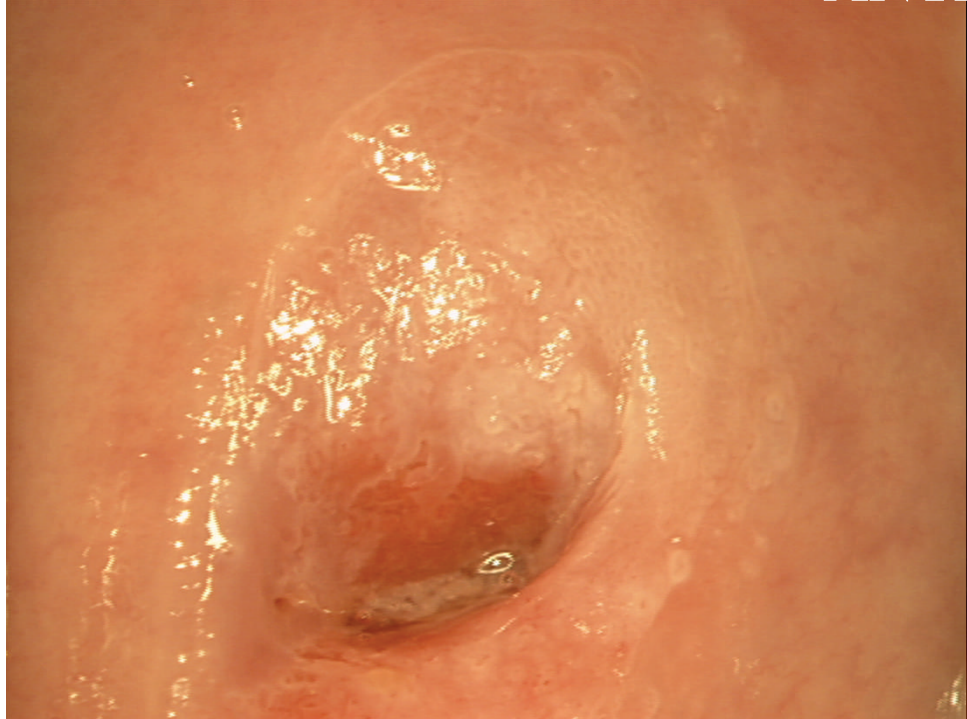

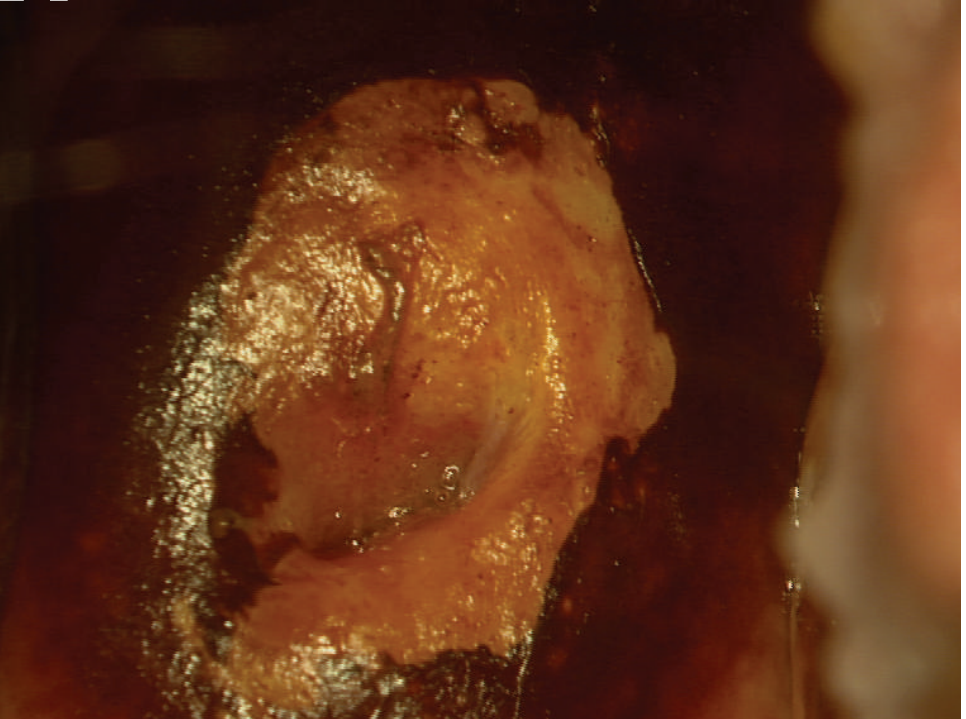

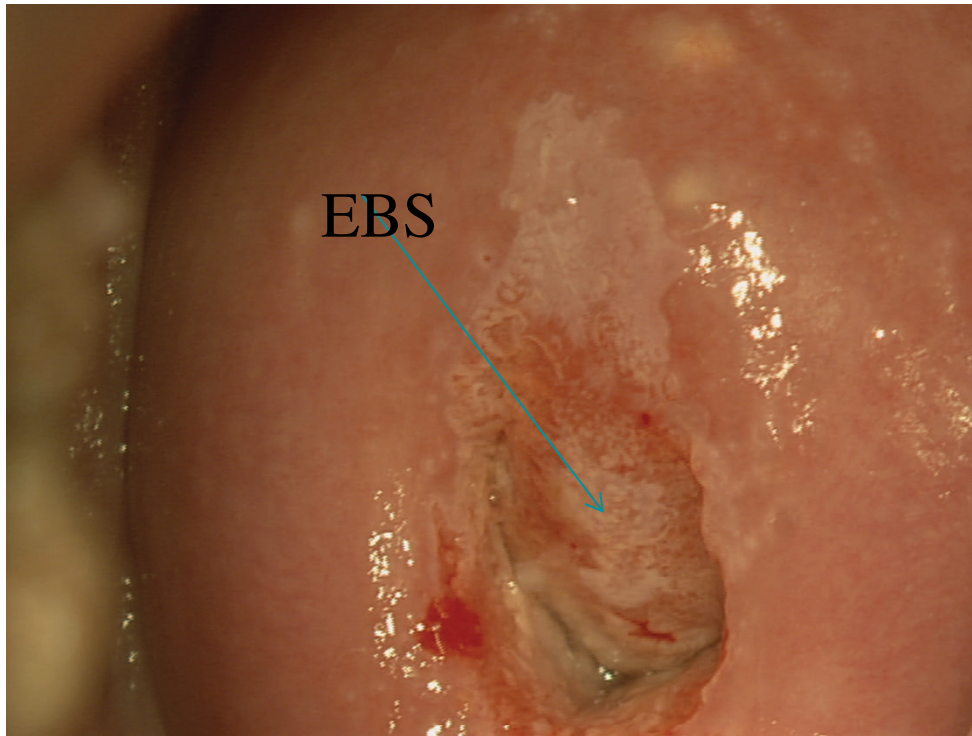

GSC non completamente viss.
NTZ
ANTZ1(EBS)
Condilomatosi

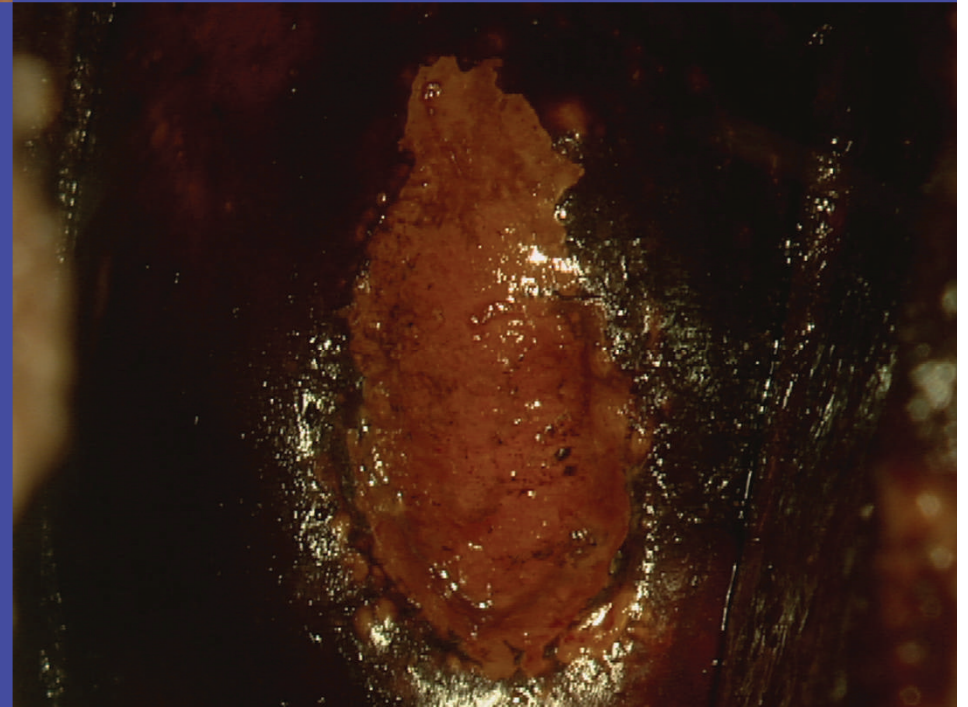

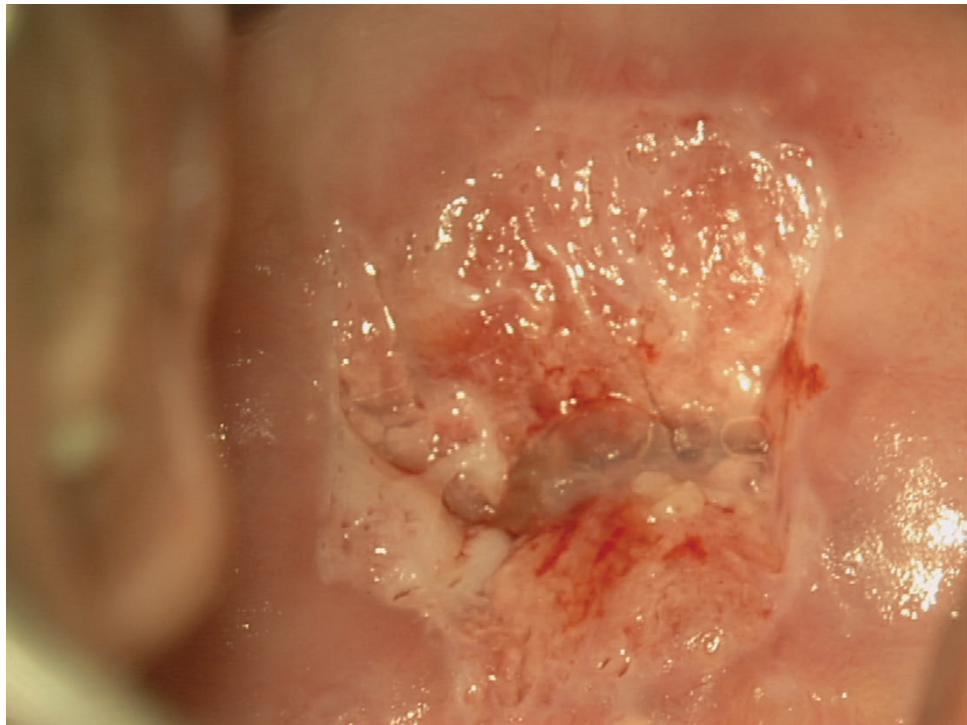

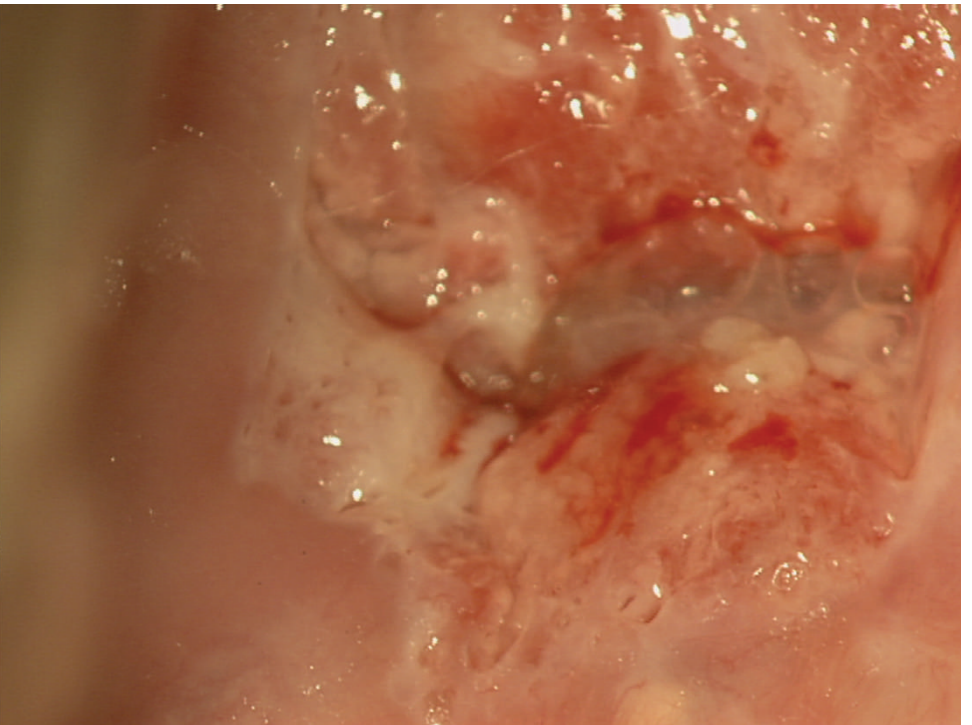

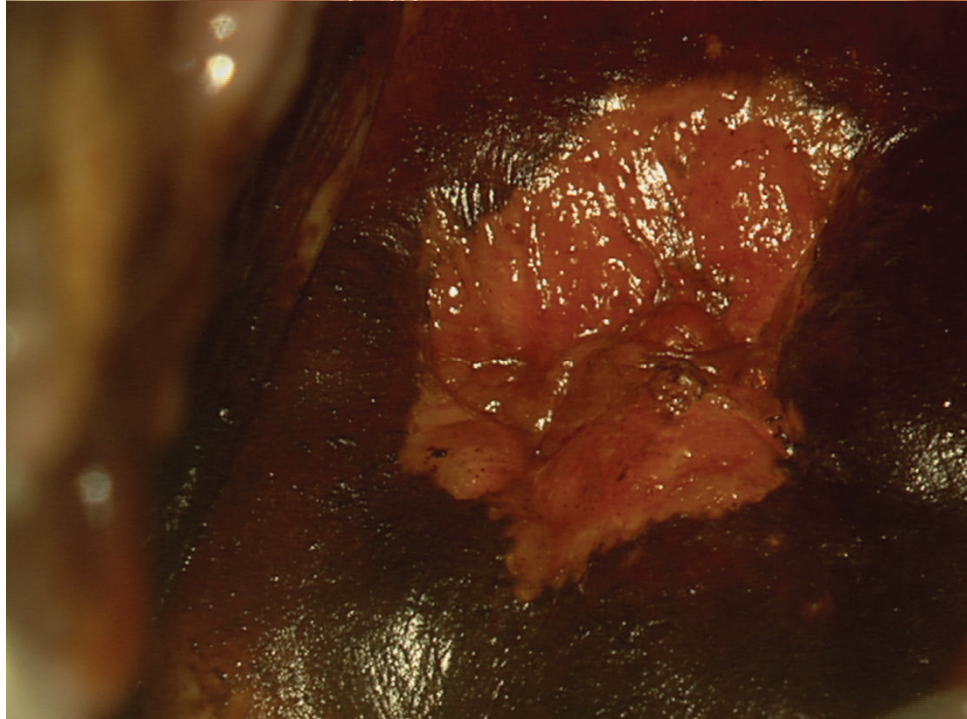

**GSC non visualizzata
ANTZ 2 (EBI,VA)
EI:, CIN III + HPV_i**



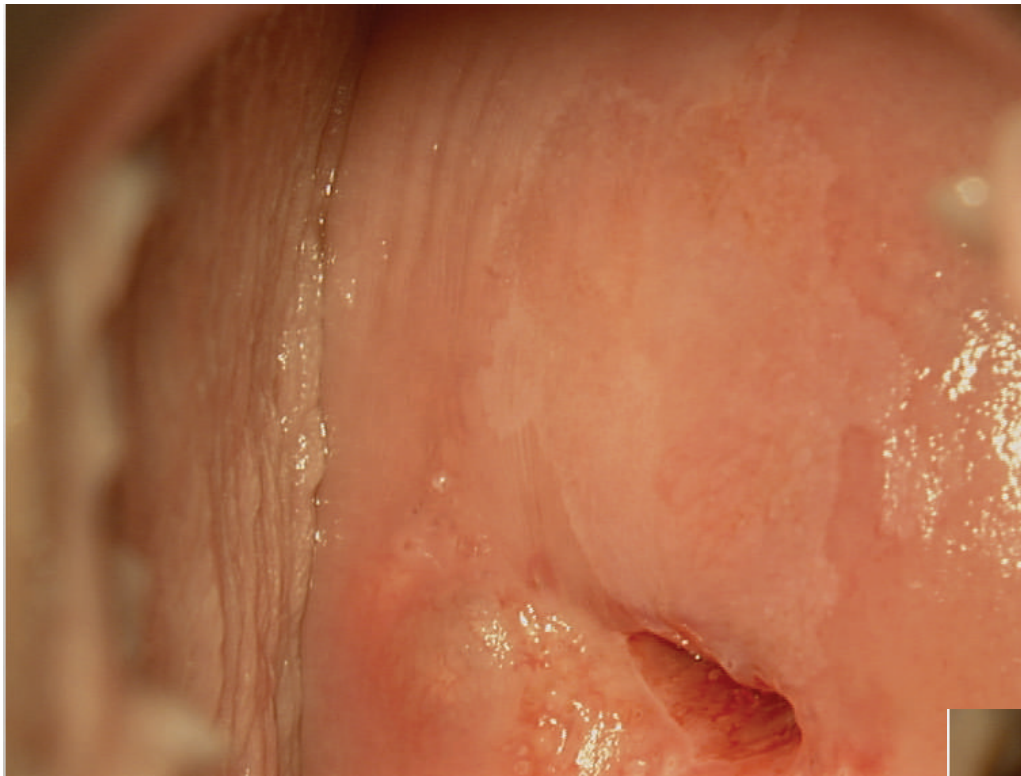

GSC periOUE
NTZ
ANTZ 1EBS)
Condilomatosi parete vaginale
laterale dx

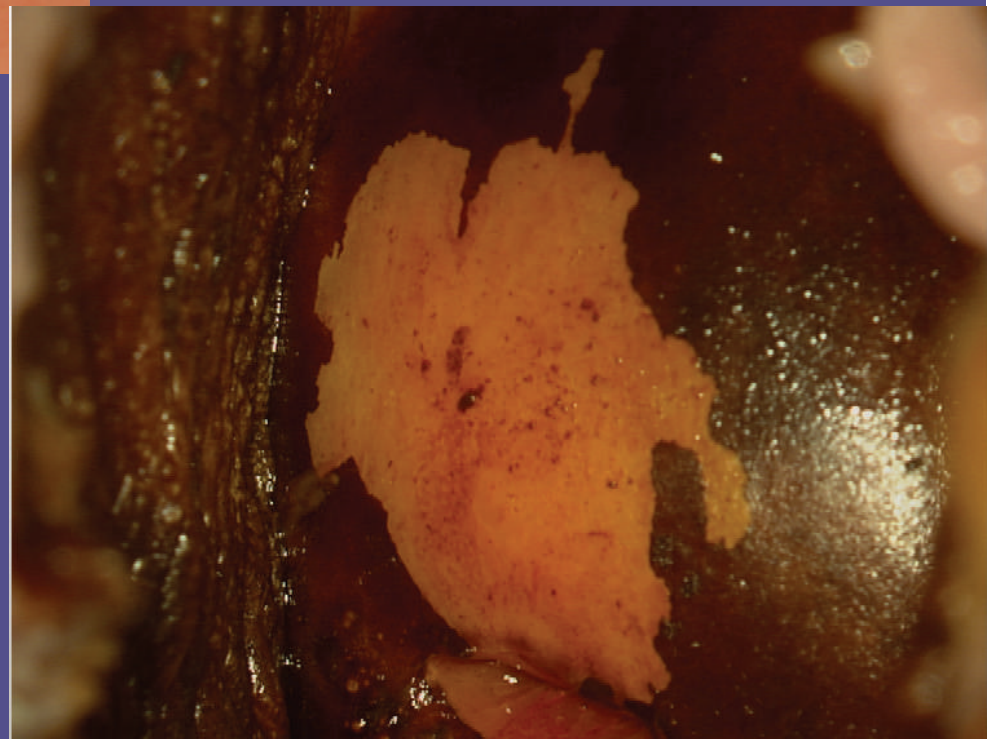

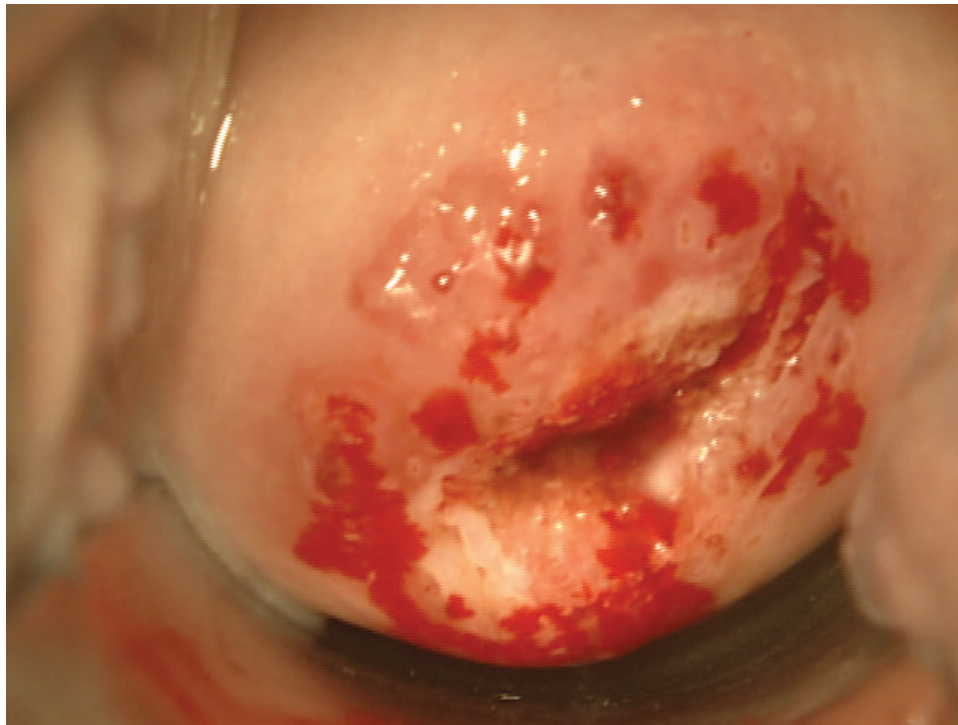

Pz.di 23 aa primo pap test:Hsil
Colposcopia: GSC visualizzata
NTZ,ANTZ 2

ANTZ 2, CIN III-HPVi





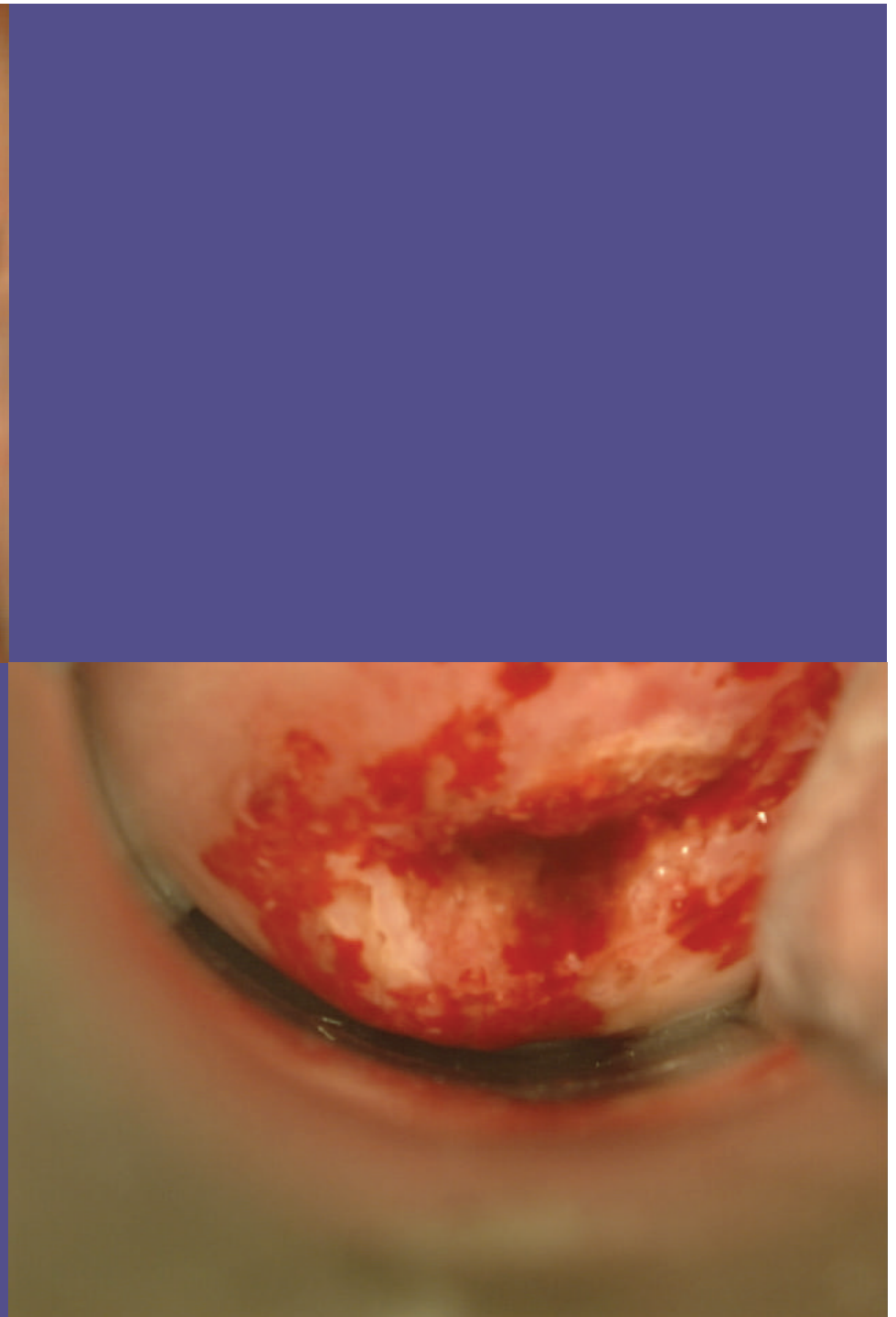

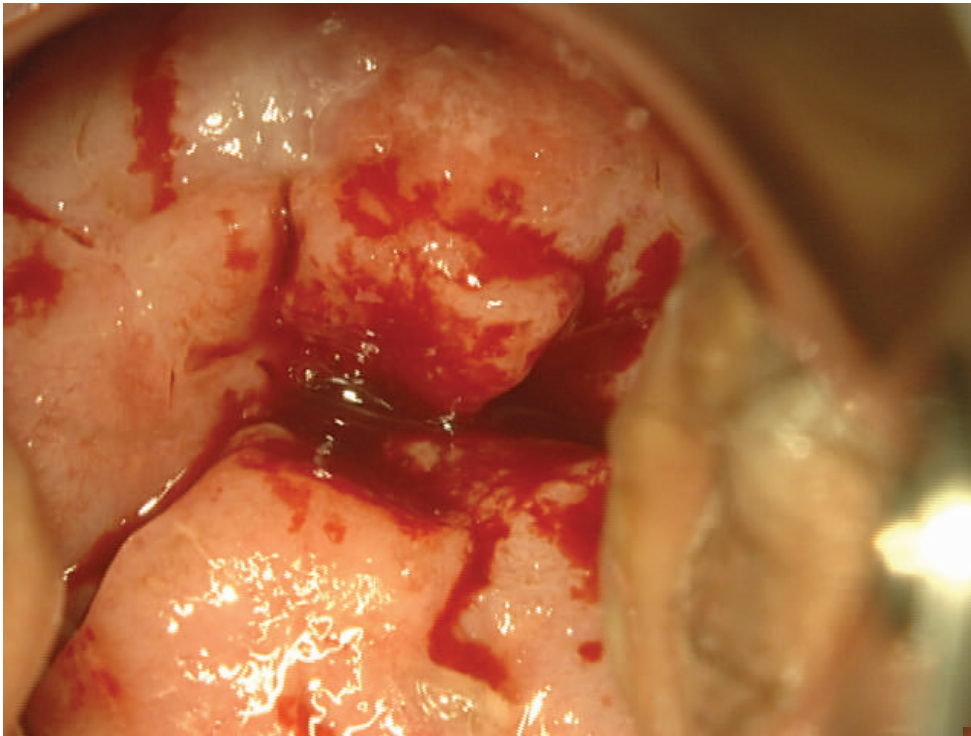

Ca. INV.

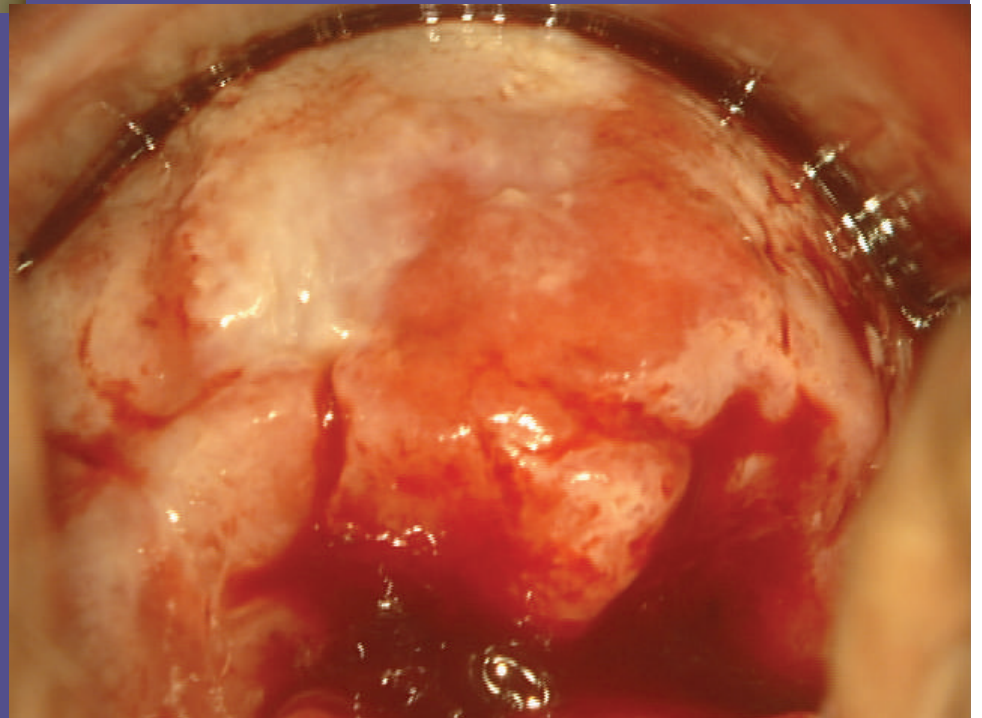

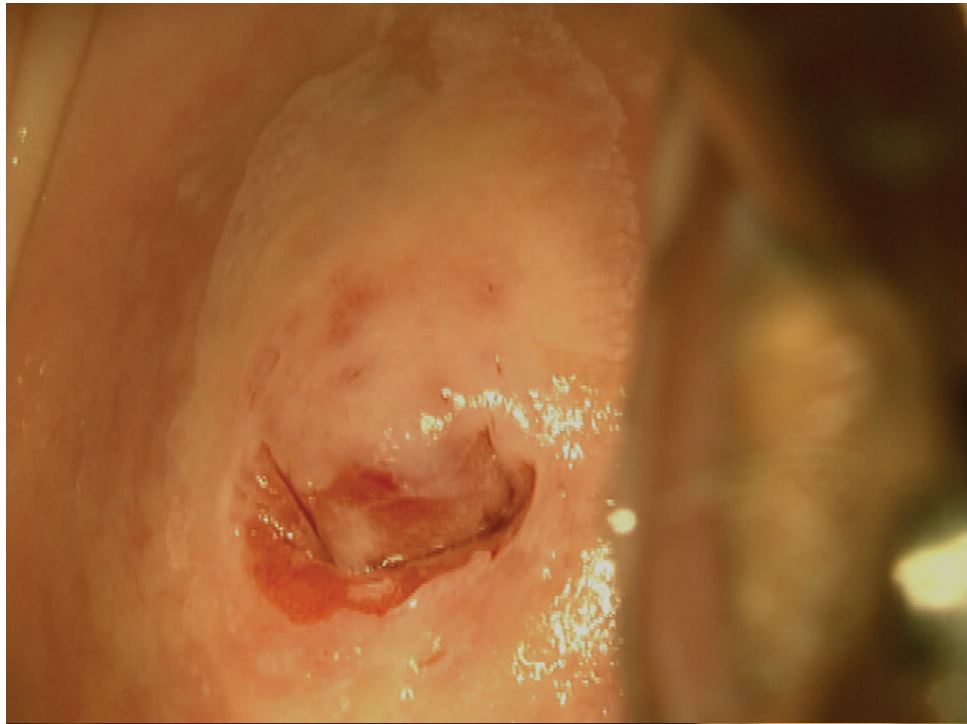

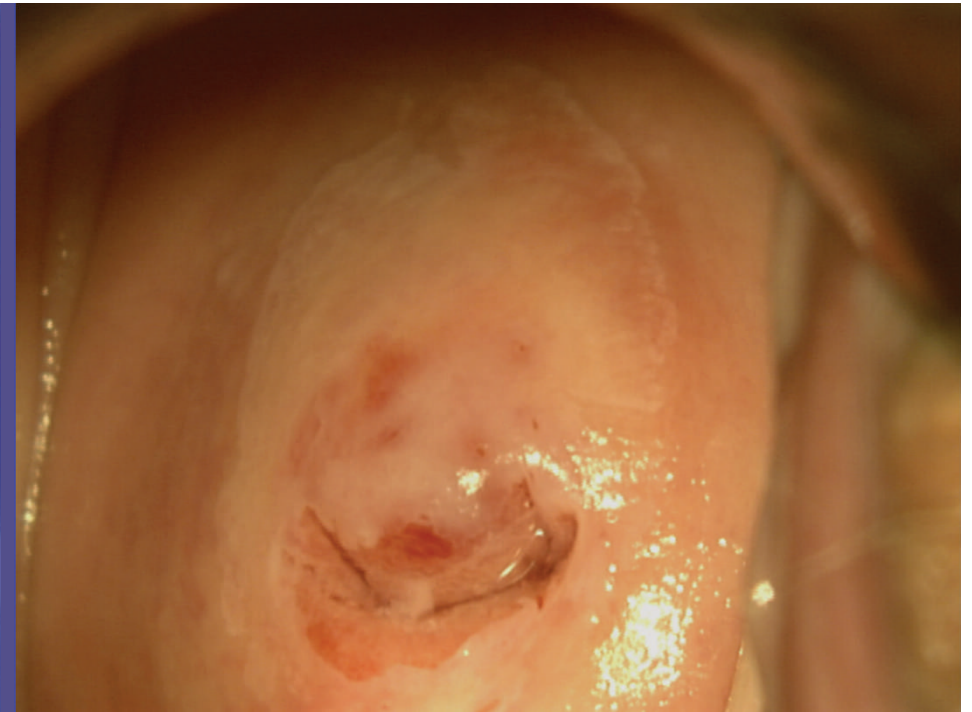

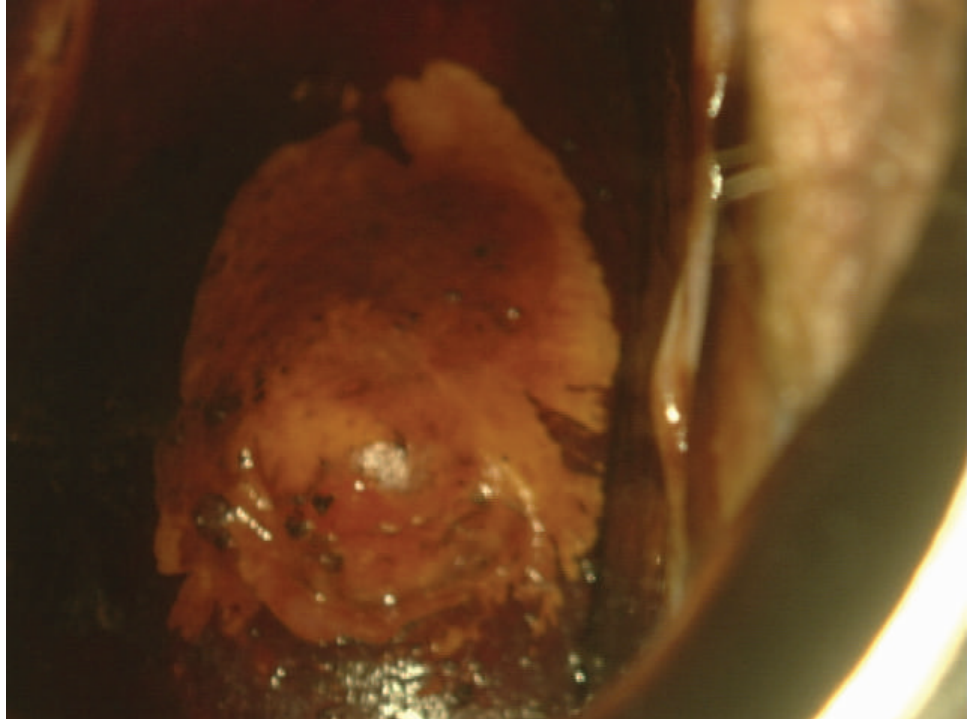

ANTZ 1-2
CIN II-HPVi



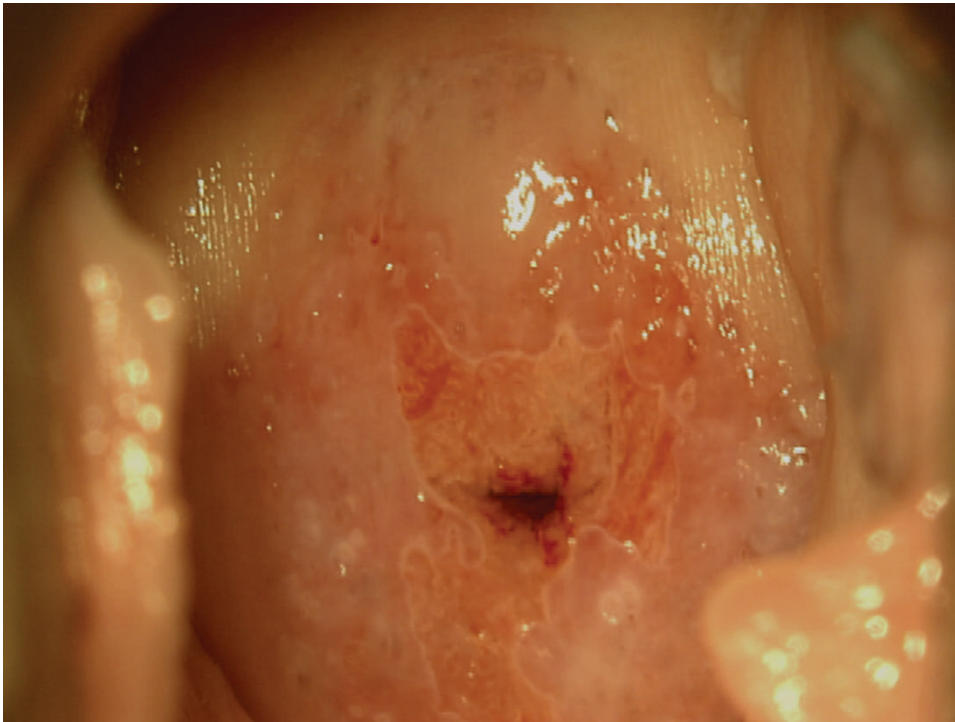

EI: CIN I HPV i



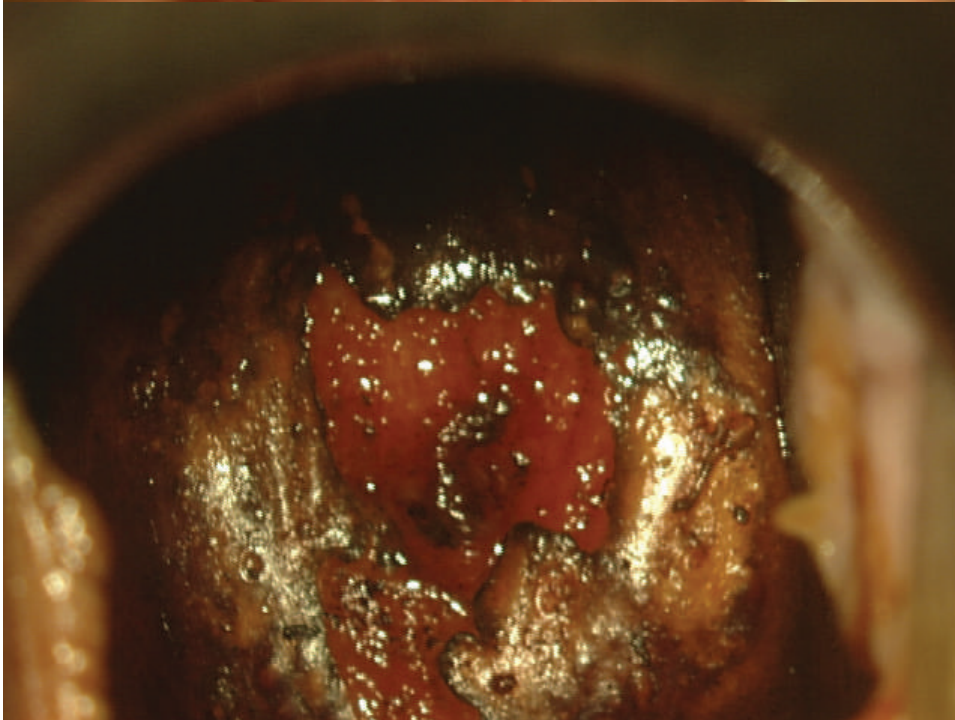

GSC VISUALIZZATA
ntz

